Zytologie



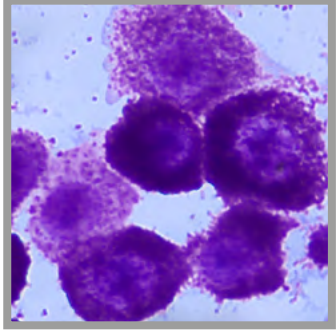

Mastzelltumor, gut differenziert, Hund

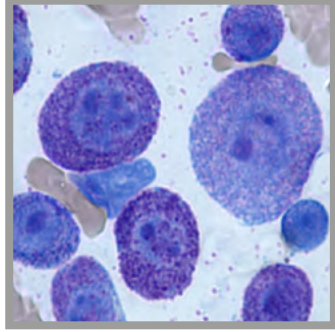

Mastzelltumor, schlecht differenziert, Hund

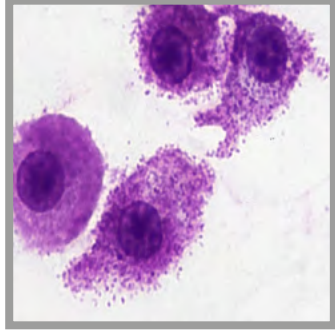

Mastzelltumor Katze

Allgemeine Malignitätskriterien



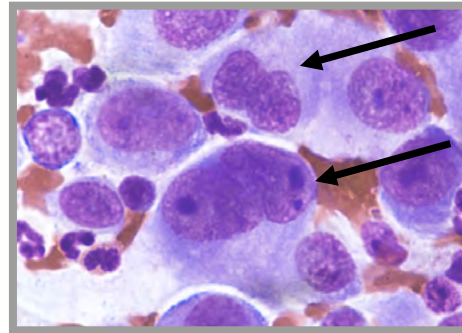

Mehrernigkeit (Pfeil), Anisozytose und Anisokaryose



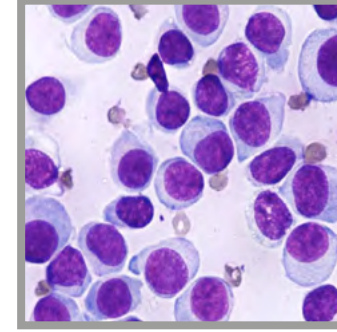

Histiozytom Hund



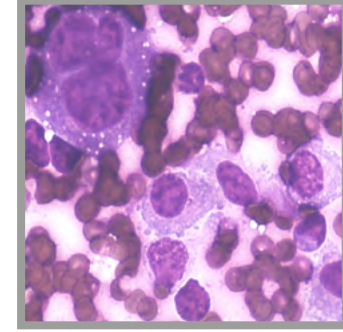

Histiocytares Sarkom Hund



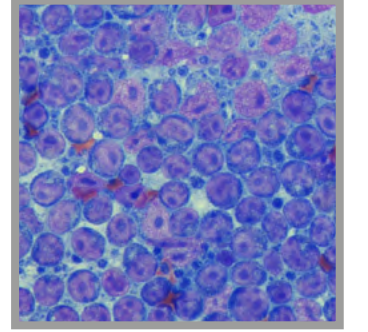

Lymphom Hund



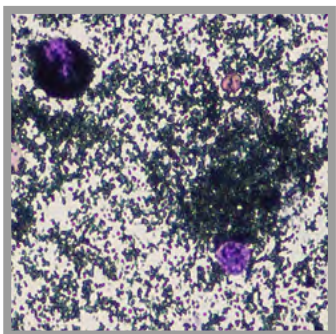

Melanozytom Hund



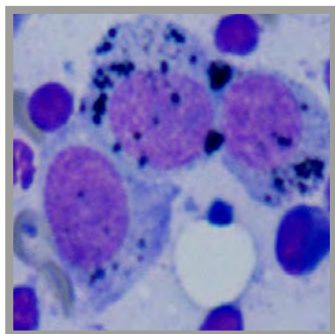

Malignes Melanom Hund



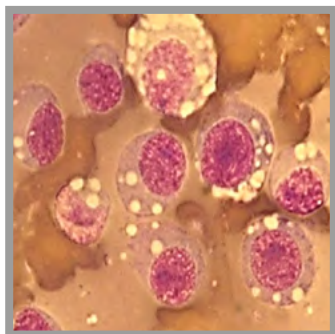

Stickersarkom Hund



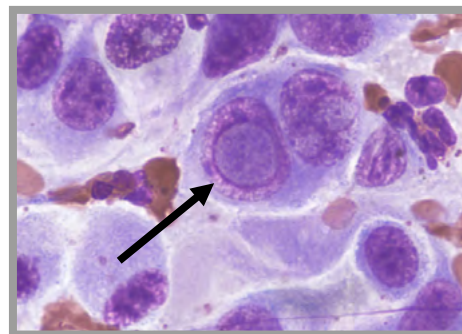

Prominente, atypische Nukleoli



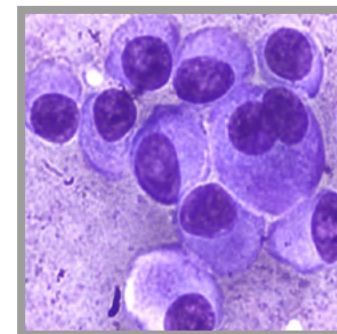

Plasmazelltumor Hund



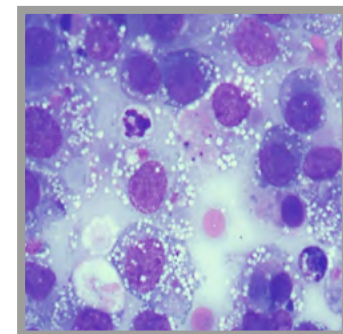

Chemodektom Katze



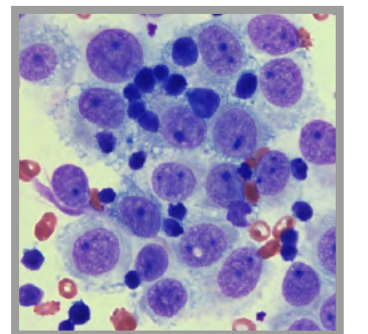

Thymom Hund



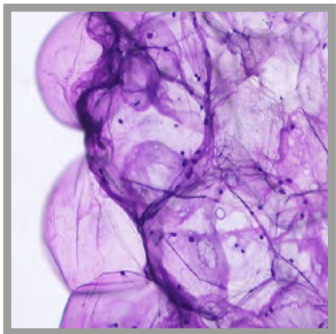

Lipom Hund



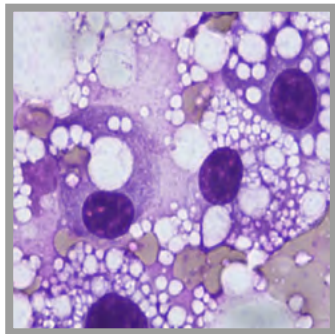

Liposarkom Hund



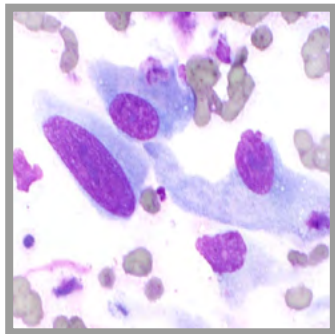

Fibrosarkom Katze



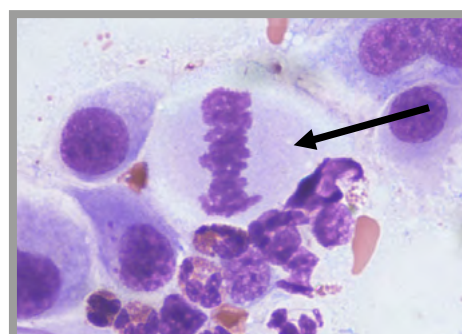

Mitosefigur



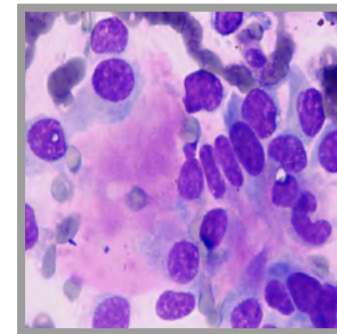

Osteosarkom Hund



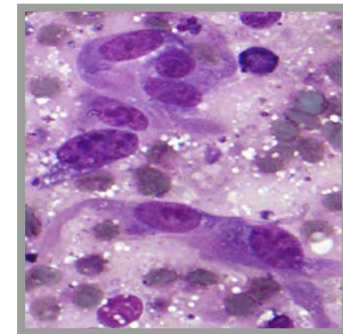

Hämangiosarkom Hund



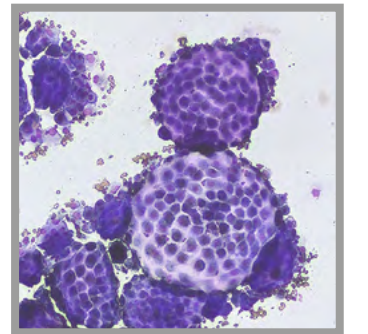

Mesotheliom Katze



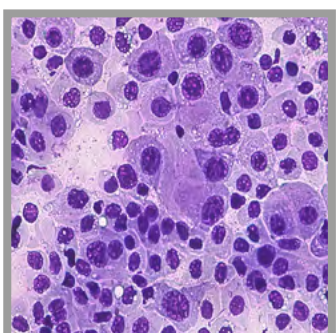

Urotheliales Karzinom Hund



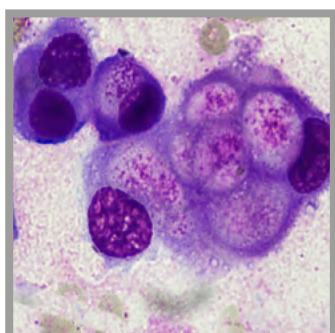

Prostatakarzinom Hund



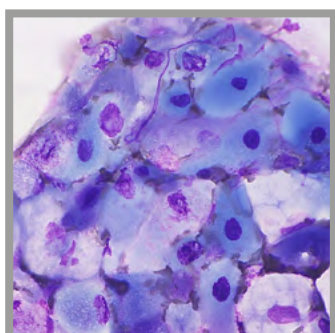

Plattenepithelkarzinom Katze



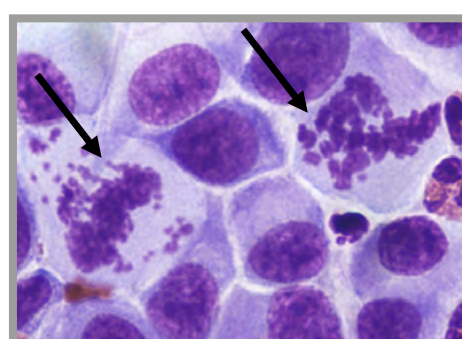

Atypische Mitosen



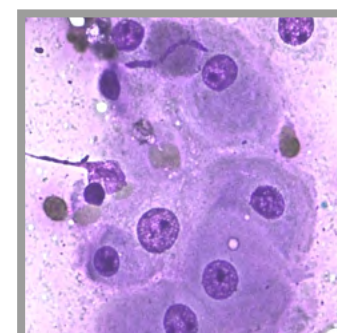

Adenom der hepatoiden Drüsen Hund



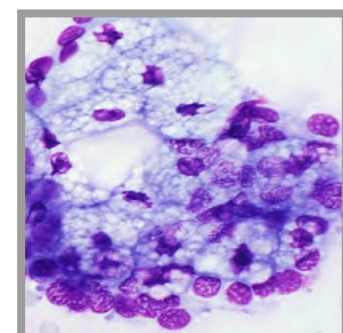

Talgdrüsenadenom Hund



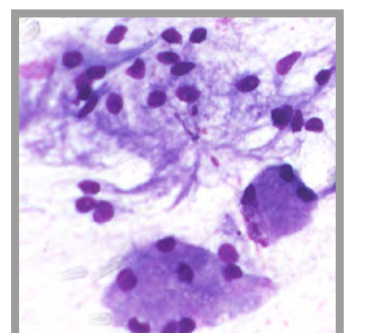

Speicheldrüse Hund



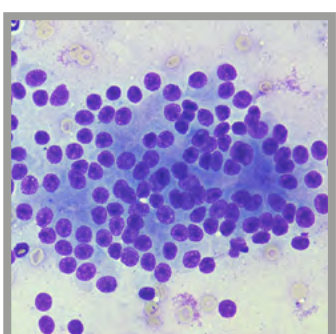

Analbeutelkarzinom Hund



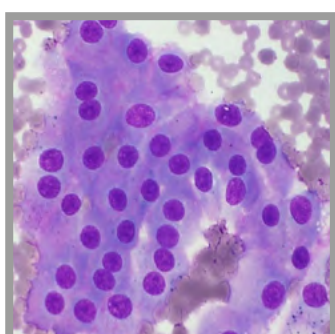

Schilddrüsenkarzinom Hund



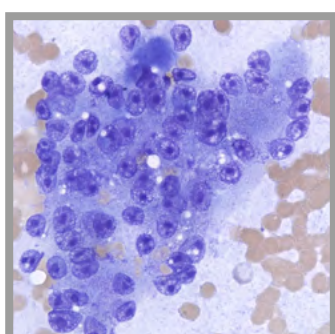

Leberkarzinom Hund



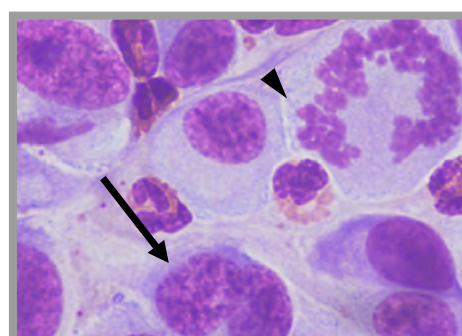

Anisozytose und Anisokaryose, Mitose (Pfeilkopf), Doppelkernigkeit (Pfeil)



Poster Zytologie



Poster Harnsediment



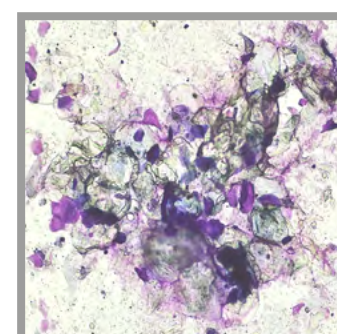

Haarfollikelzyste Hund



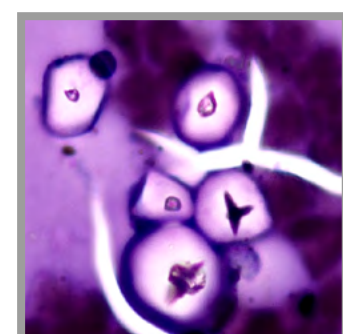

Talkum



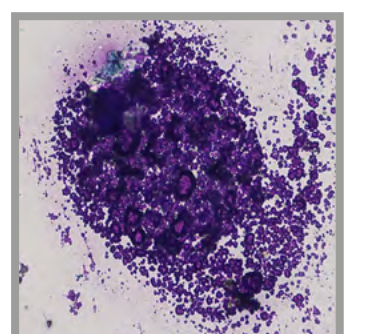

Ultraschallgel