Hämatologie

Vögel



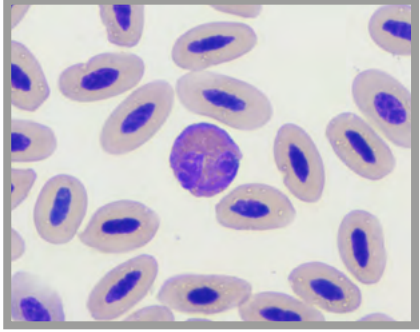

Heterophiler Granulozyt
Gelbbruststara



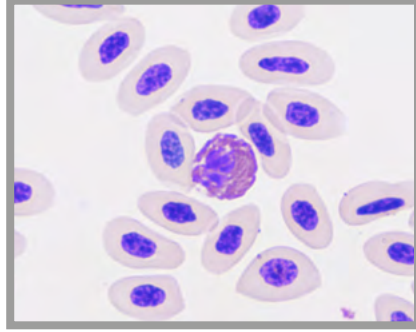

Heterophiler Granulozyt Huhn



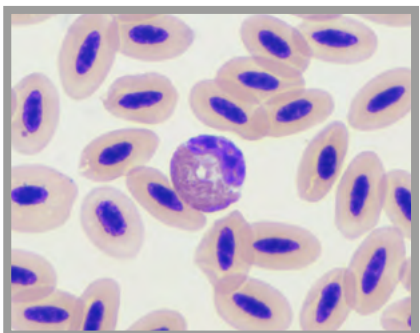

Heterophiler Granulozyt
Gerfalke



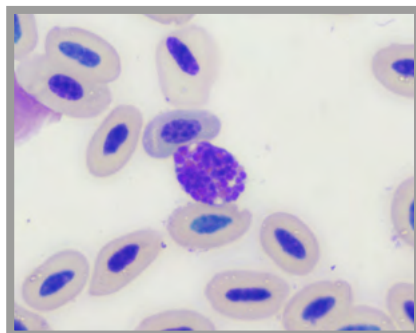

Eosinophiler Granulozyt
Gelbbruststara



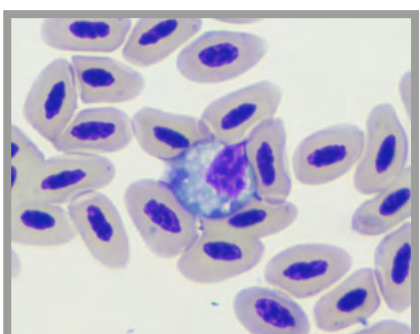

Eosinophiler Granulozyt
Graupapagei



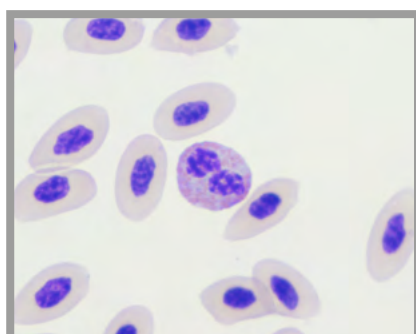

Eosinophiler Granulozyt Huhn



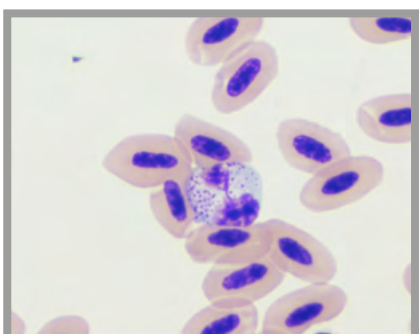

Eosinophiler Granulozyt
Gerfalke



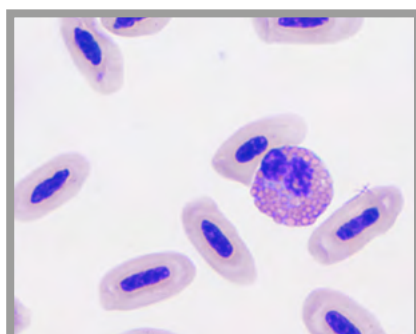

Eosinophiler Granulozyt
Seadler



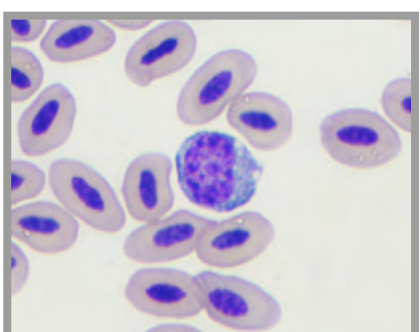

Lymphozyt
Gelbbruststara



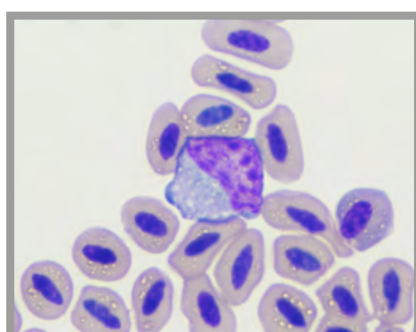

Reaktiver Lymphozyt
Gelbbruststara

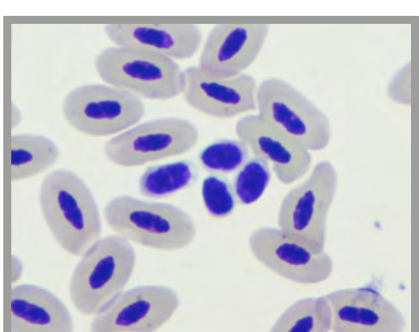

Thrombozyten
Graupapagei

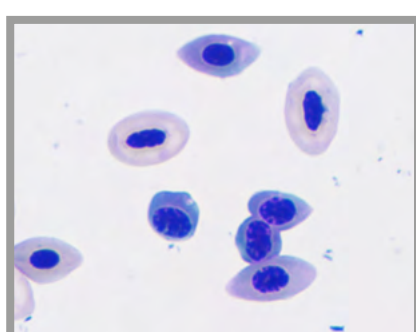

Unreife Erythrozyten
Graupapagei

Besonderheiten



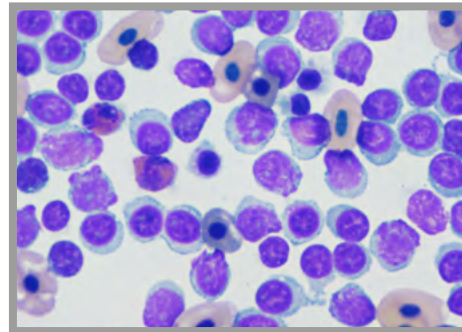

Lymphatische Leukämie
Laufente



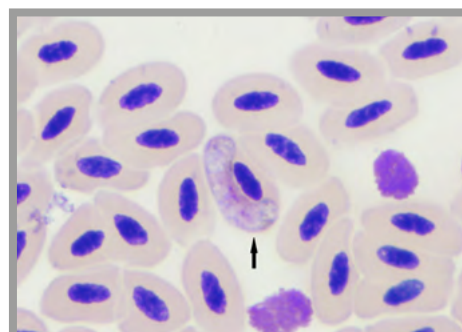

Hemoproteus spp.
Mittelmeermöwe



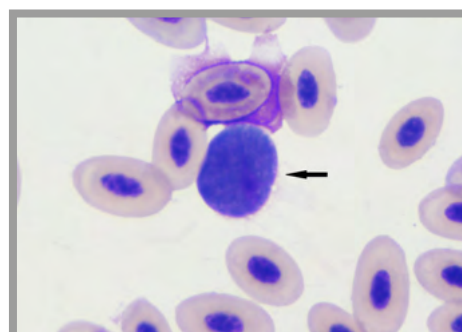

Leukozytozoon spp.
Mäusebussard

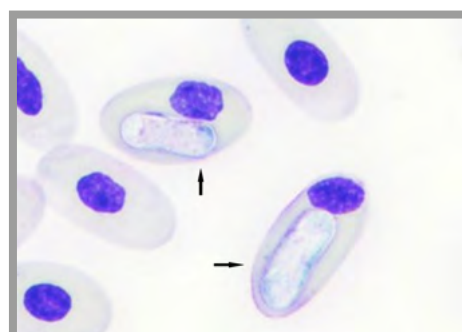

Hemolivia spp.
Maurische Landschildkröte

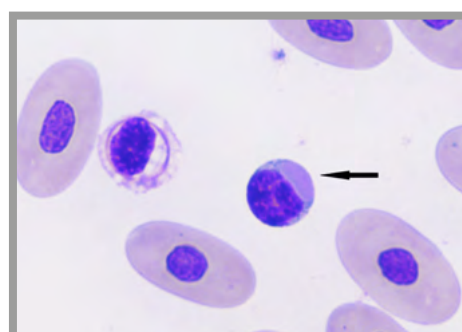

Inclusion body disease (IBD)
Abgottschlange

Reptilien



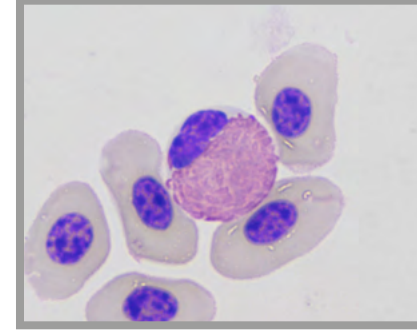

Heterophiler Granulozyt
Griechische Landschildkröte



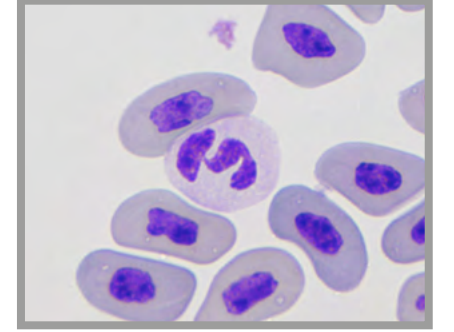

Heterophiler Granulozyt
Jemenchamäleon



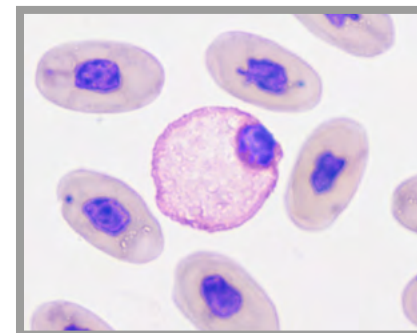

Heterophiler Granulozyt
Hundskopfboa



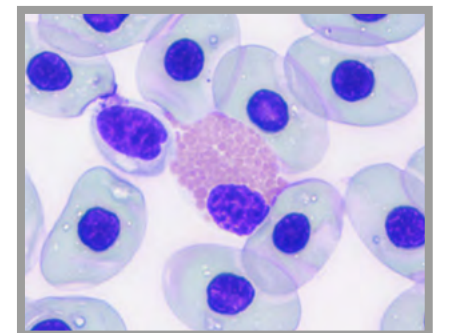

Eosinophiler Granulozyt
Dosenschieldkröte



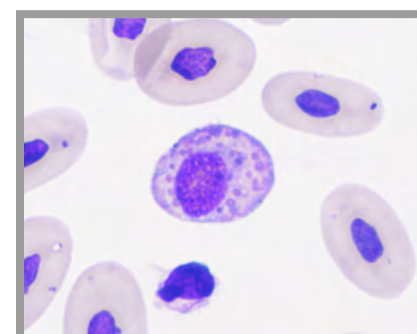

Eosinophiler Granulozyt
Bartagame



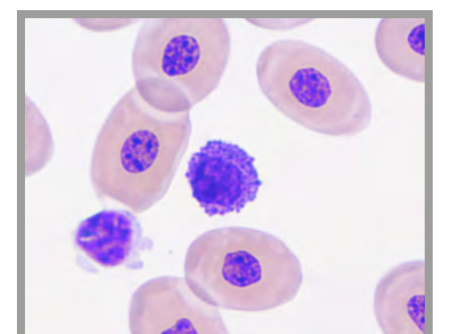

Eosinophiler Granulozyt
Texas-Klapperschlange



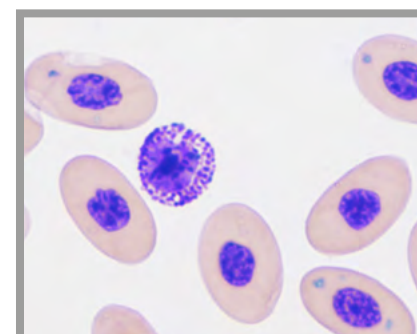

Basophiler Granulozyt
Dosenschieldkröte



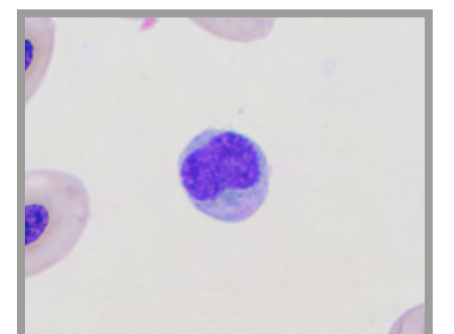

Lymphozyt
Griechische Landschildkröte



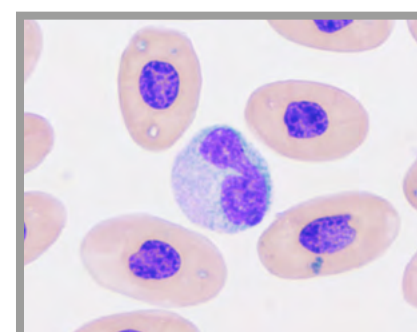

Monozyt
Dosenschieldkröte



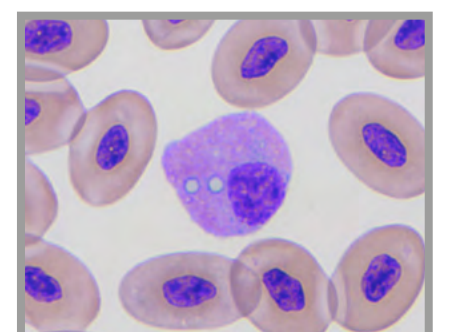

Azurophiler
Texas-Klapperschlange



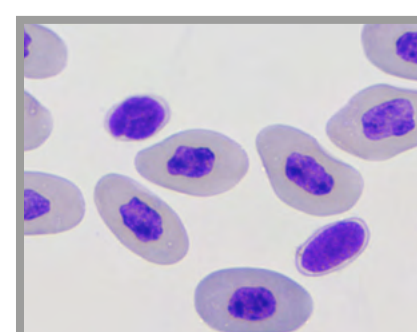

Thrombozyten
Jemenchamäleon



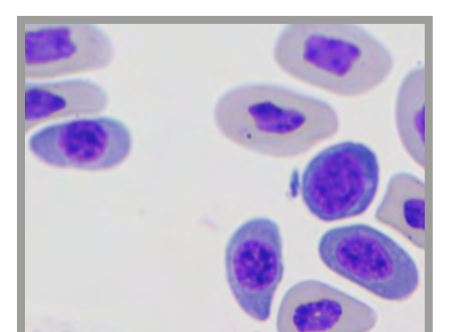

Unreife Erythrozyten
Jemenchamäleon