Hämatologie

Nutztiere



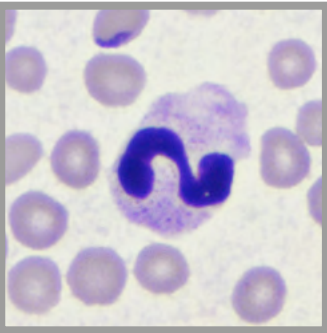

Segmentierter neutrophiler Granulozyt Rind



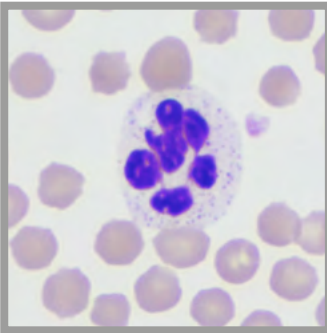

Segmentierter neutrophiler Granulozyt Schaf



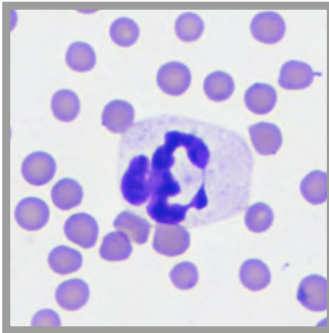

Segmentierter neutrophiler Granulozyt Ziege



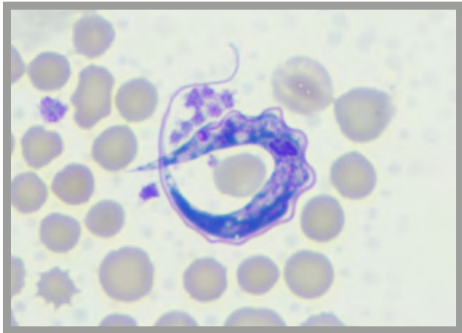

Trypanosomen Rind



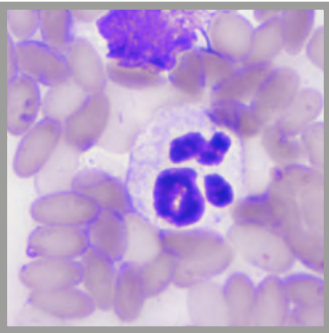

Segmentierter neutrophiler Granulozyt Alpaka



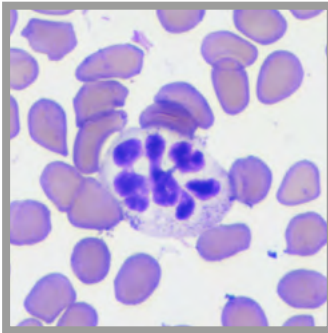

Hypersegmentierter neutrophiler Granulozyt Rentier



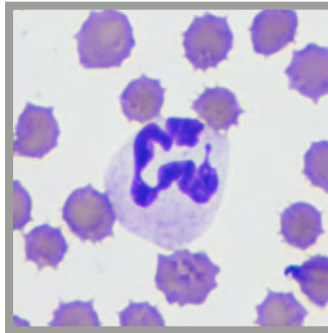

Segmentierter neutrophiler Granulozyt Schwein



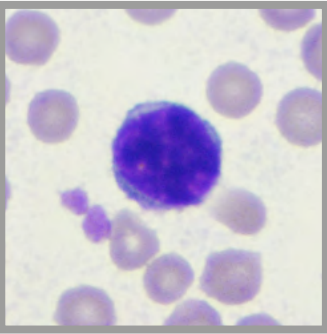

Standard-Lymphozyt Rind



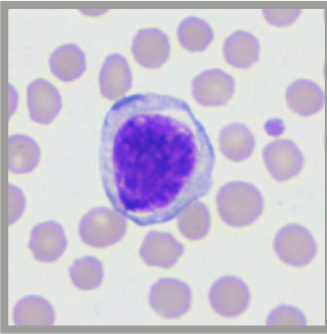

Reaktiver Lymphozyt Schaf



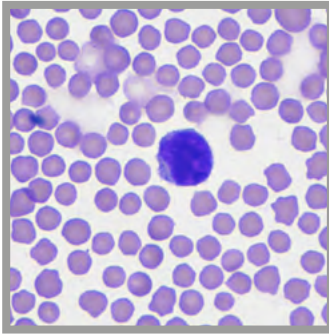

Standard-Lymphozyt Ziege



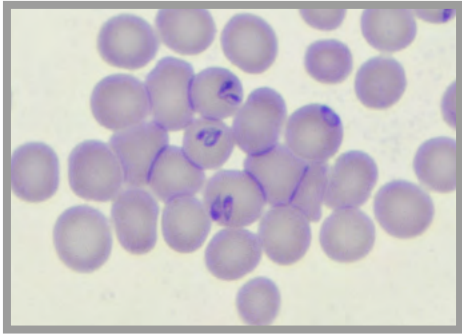

Babesien Rind



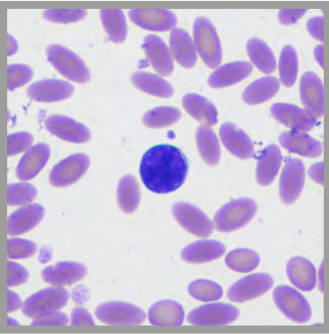

Standard-Lymphozyt Alpaka



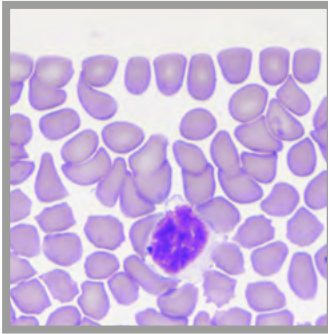

Standard-Lymphozyt Rentier



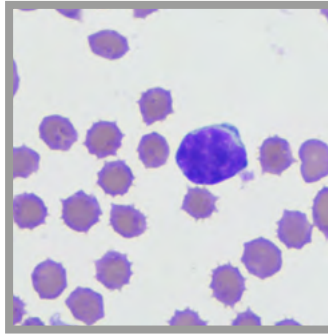

Standard-Lymphozyt Schwein



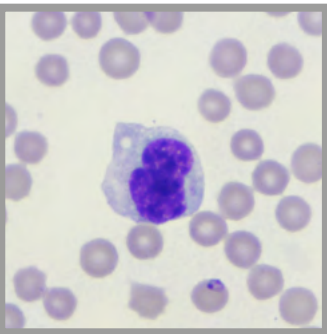

Aktivierter Monozyt Rind



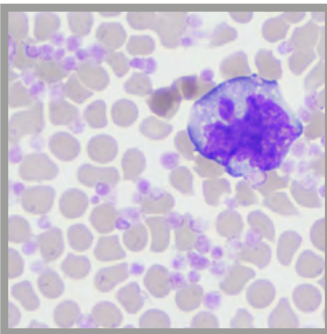

Aktivierter Monozyt Schaf



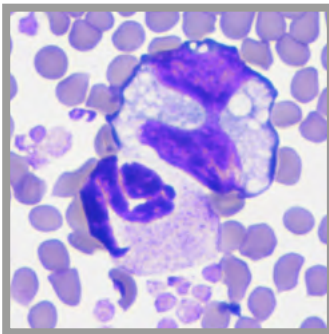

Aktivierter Monozyt (oben), segmentierter neutrophiler Granulozyt (unten) Ziege



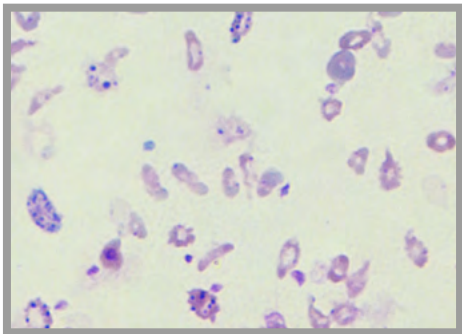

Eperythrozoon Schaf



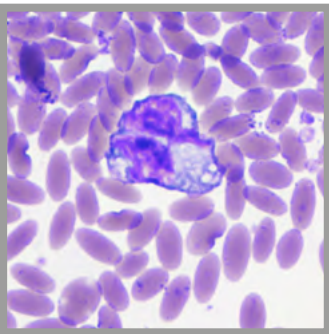

Aktivierter Monozyt Alpaka



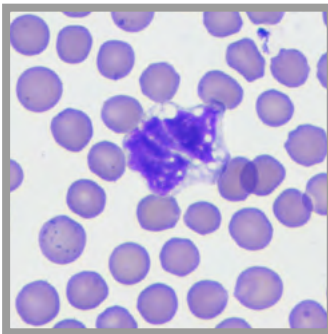

Aktivierter Monozyt Rentier



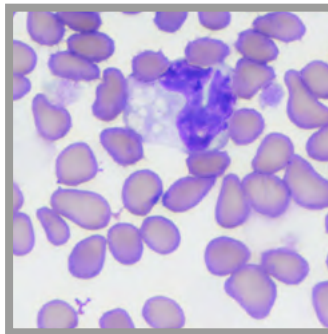

Aktivierter Monozyt Schwein



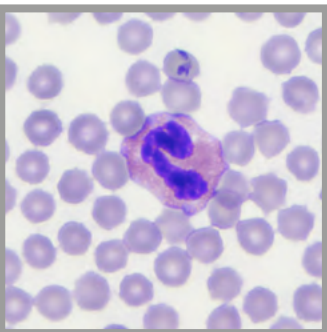

Eosinophiler Granulozyt Rind



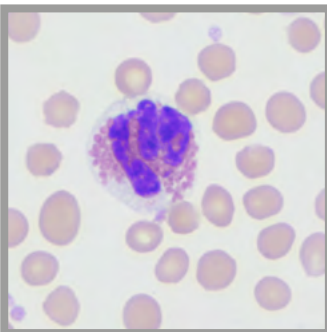

Eosinophiler Granulozyt Schaf



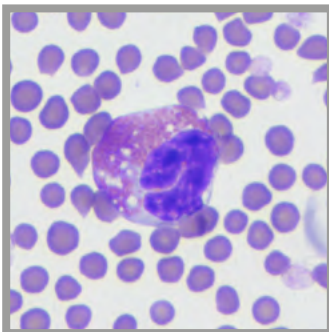

Eosinophiler Granulozyt Ziege



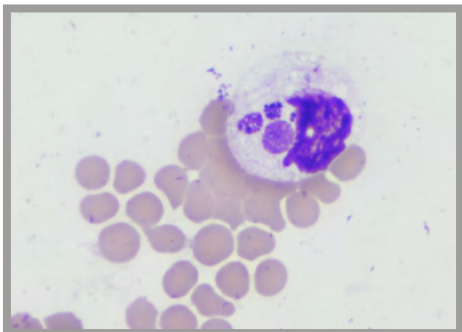

Anaplasmen Rind



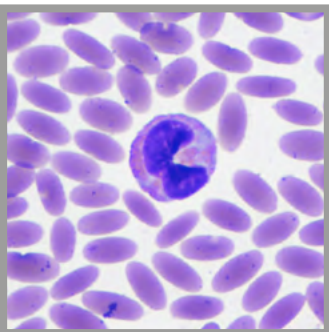

Eosinophiler Granulozyt Alpaka



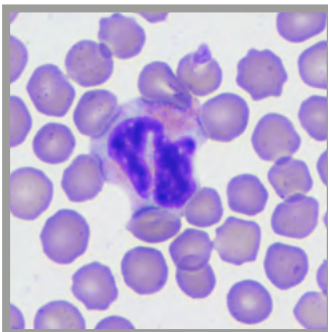

Eosinophiler Granulozyt Rentier



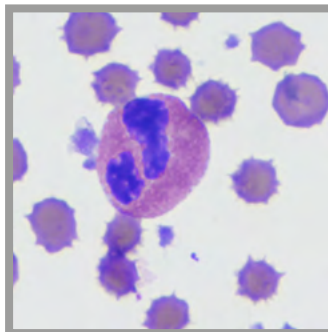

Eosinophiler Granulozyt Schwein



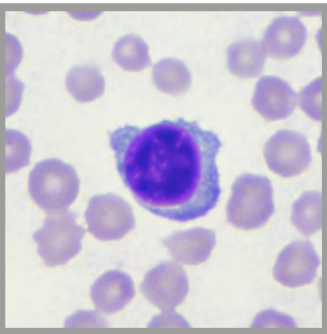

Reaktiver Lymphozyt Rind



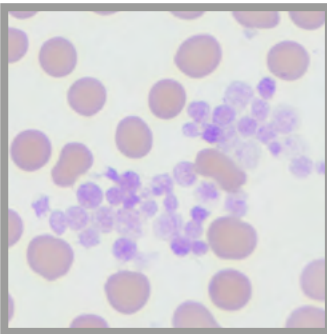

Thrombozytenaggregat Schaf



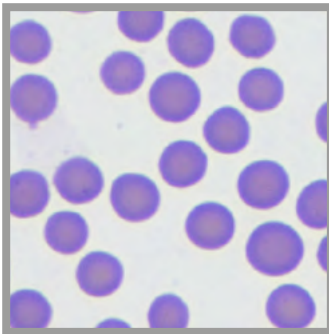

Erythrozyten Ziege



Blutausstrich Färben



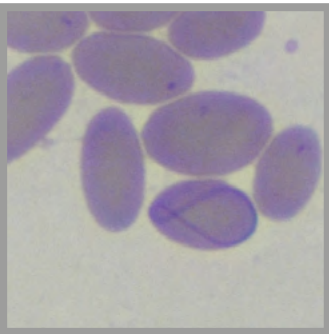

Erythrozyt mit Cabot-Ringen Alpaka



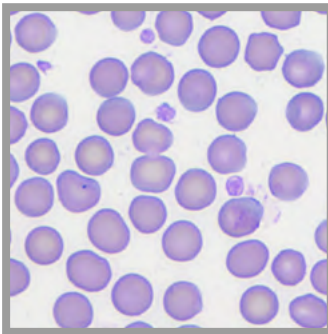

Erythrozyt Rentier



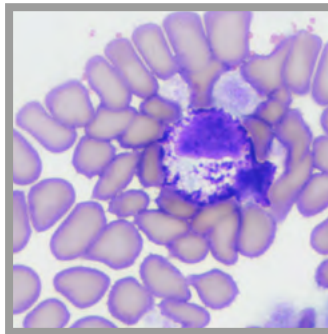

Basophiler Granulozyt Schwein